

LITIGATION GRAPHICS • DEMONSTRATIVE CASE STUDY

# Healthcare & Medical Injury

*Clinical evidence translated for judges and juries.*

FIVE DEMONSTRATIVE PANELS

[VIEW THE FULL CASE STUDY • PDF](#) →



CASE 01 · ANATOMICAL EVIDENCE

# Mapping the Injury

*Clinical findings, rendered for a jury.*



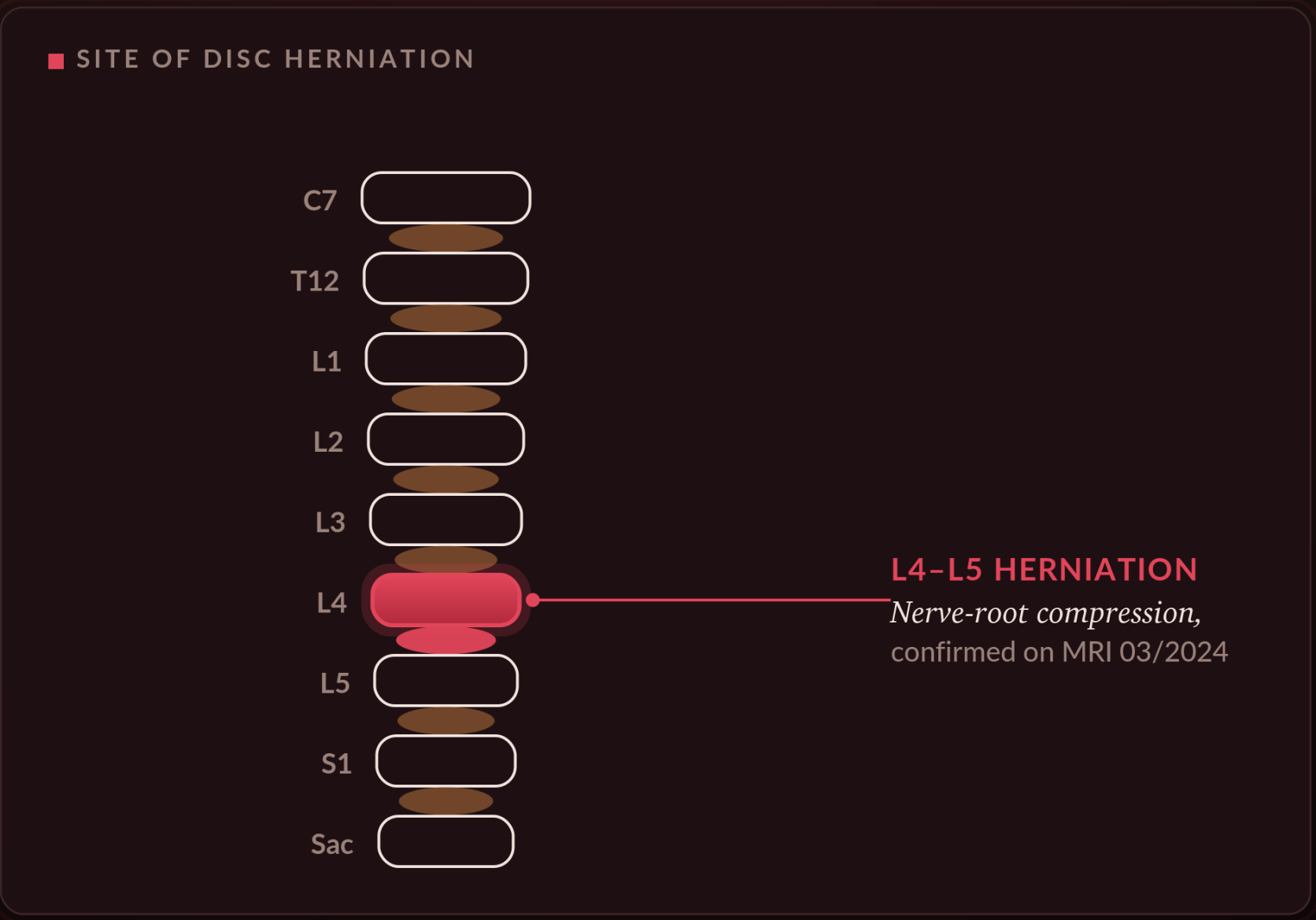

**L4-L5**

herniation site

**40%**

canal narrowing

**18 mo**

since injury

CASE 02 · CHRONOLOGY

# The Timeline of Care

*Eighteen months of treatment, sequenced.*

■ FROM INCIDENT TO PRESENT



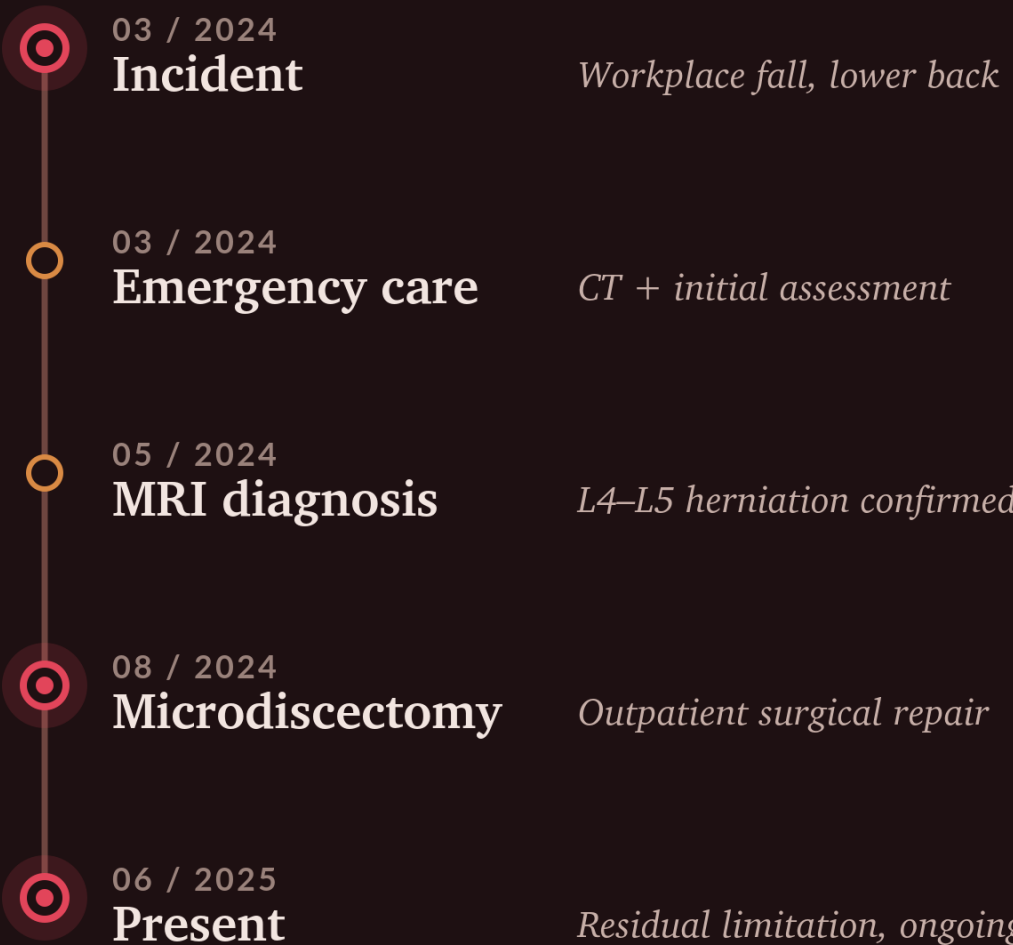

76

encounters

24

PT sessions

18 mo

span

CASE 03 · ECONOMIC DAMAGES

# The Cost of Care

*Past and projected medical expense.*



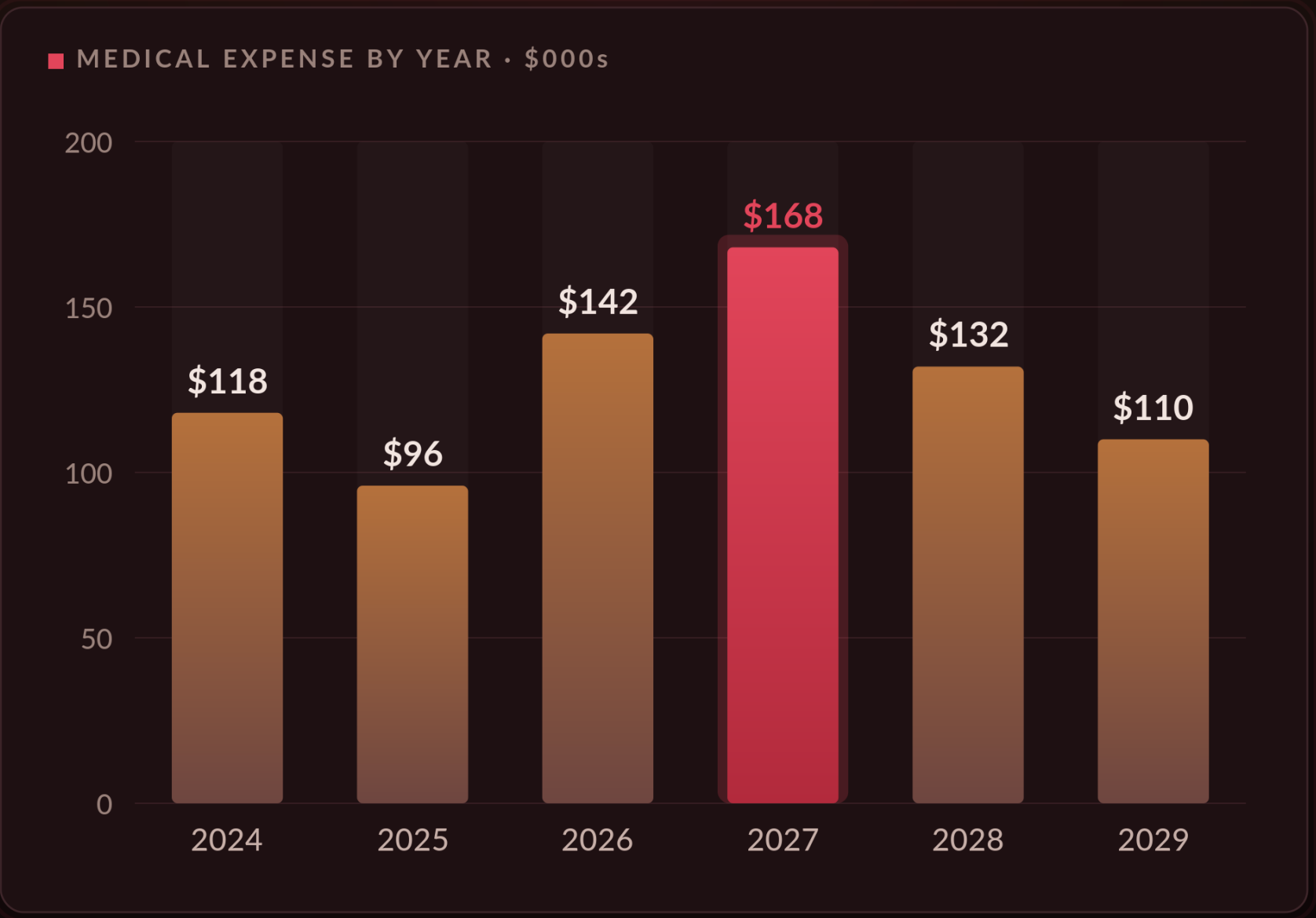

**\$708k**

past medical

**\$1.2M**

lifetime projection

**18 mo**

of care



CASE 04 · DIAGNOSTIC IMAGING

# Reading the Scan

*What the imaging shows, annotated.*



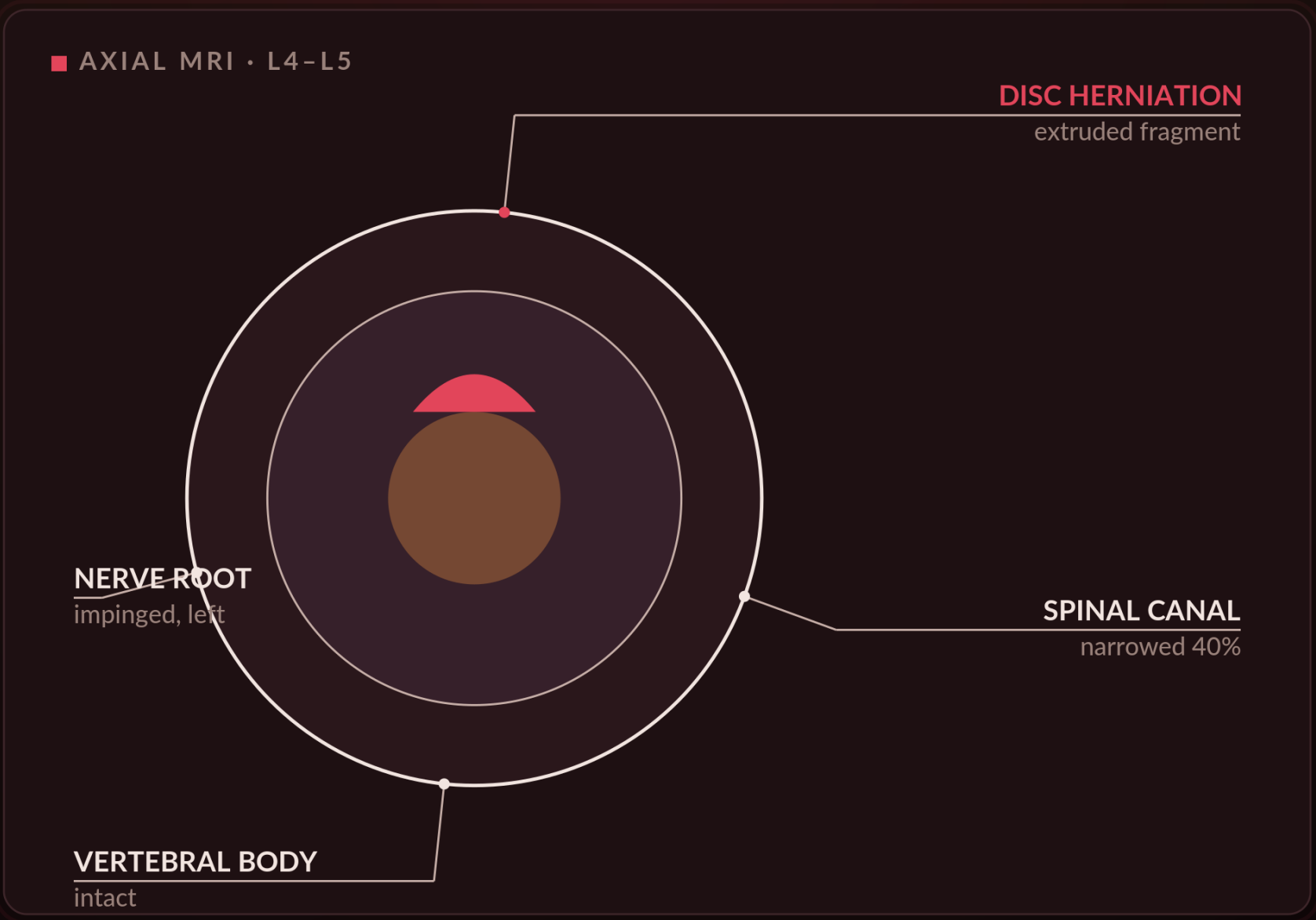

**L4-L5**

disc extrusion

**40%**

canal narrowed

**+170%**

function, post-op

CASE 05 · PRESENTATION

# Before the Jury

*The exhibit, the moment it is shown.*

■ ON THE COURTROOM SCREEN

EXHIBIT 14 – ANATOMY OF INJURY



*“The MRI shows a clear extrusion at L4–L5,  
consistent with the mechanism of injury.”*

— Board-certified orthopedic surgeon



**3.2x**

comprehension

**82%**

recalled it

**18 mo**

in one image